





Reg No: 218159 LPD No: 2340101 Ward/Bed: ICU/13 Consultant: Dr. K. P. Jindal
 Patient Name: Mr. Abhay W/S/O: P. K. Kesh Age: 10y Sex: M / F
 Address: H/o Tamer Kumber BTP Ph. No. _____
 D.O. Admission & Time: 31/08/2025 D.O. Operation & Time: _____
 D.O. Discharge & Time: _____ D.O. Delivery & Time: _____

Final Diagnosis: _____
 Chief complaints with Duration: - Outside vital @ 1:30
 - High grade fever for 2 months
 - chills (on/off)
 - Not passed stool since 3 days.
 - Irritable, no oral intake.
 - Weak, unwell.
 - Altered behaviour.

Vitals
 BP: 116/72 mm/Hg
 HR: 72 bpm
 RR: 30/min
 Sat: 100%
 Temp: 102.3 F
Examination
 CNS: Irritable but conscious & oriented.
 CVS: S1, S2 @, no murmurs.
 Resp: Bk chest clear.
 Abd: Soft, Tender @.
 Local: _____

Past History:
 DM: NAD HT: NAD
 CAD: _____ Asthma: _____
 Any other (Medical/Surgical): H/O TB in grand mother 4 years back
 Allergies: no any allergic history.
 Medication History: _____

Nutritional Screening: ☐ Diabetic ☐ Diet Non Diabetic ☐ Type of Diet _____
 Last Three Month Appetite: ☐ Increase ☐ Decrease ☐ No change
 Dietician Inform: ☐ Yes ☐ No ☐ Not know it ☐ yes specify _____

Pain Scale: Wong-Baker FACES

NO PAIN	HURTS LITTLE BIT	HURTS LITTLE MORE	HURTS EVEN MORE	HURTS WHOLE LOT	HURTS VERY MUCH

Pain: Yes ☒ No ☐ If yes score (1-5): 2
 Location: w/belly
 Duration: 12
 Sharp / Dull / Aching / Burning: _____
 Action Needed Yes ☒ No ☐

Reg. No. : 218159
 Name: Mst. ARHAY
 Examination: 31/08/25
 Date: 31/08/25
 Sex: F
 Age: 10 Y / M

Medical Laboratory, Raj Jindal Hospital and Research Center Pvt. Ltd.
 S.P. Mukherjee Nagar, Bharatpur-321001 (Raj.)
 Contact No. : 05644-294560, 9929711555, 9414025942 E-mail: rjhospital@gmail.com, www.jindalhospital.in



Mst. ARHAY
 10 Y / M
 Patient : KAPIL JINDAL
 Registration No

Reg. No : 218159
 Accession No. : 0250831050
 Bill / IPD No. : OB23392649

IPD/OPD: OPD
 Category : GENERAL

Accession No

BIOCHEMISTRY**

Report Gen At : 31-08-2025 12:38PM

Sample Collected: 31-08-2025 10:47AM
 Sample Type: BLOOD
 Test Name
 SODIUM
 POTASSIUM
 CHLORIDE
 Remarks :

Status	Results	Unit	Biological Reference Range
L	127.57	mmol/L	136-150
L	3.19	mmol/L	3.50-5.0
L	85.02	mmol/L	98-106

CLINICAL PATHOLOGY REPORT*

Report Gen At : 31-08-2025 12:38PM

Sample Collected: 31-08-2025 10:47AM
 Sample Type: Urine
 Test Name
 URO
 BILIRUBIN
 KETONES
 blood.
 Protein.
 NITRITE
 Leukocytes
 Glucose
 Specific Gravity
 pH
 RBC
 WBC
 OTHER RESULT
 Remarks :

Status	Results	Unit	Biological Reference Range
	Normal	umol/L	NORMAL
	NEGATIVE	umol/l	NEGATIVE
	NEGATIVE	mmol/L	NEGATIVE
	NEGATIVE	cell/uL	NEGATIVE
	+-	g/L	NEGATIVE
	NEGATIVE	umol/L	NEGATIVE
	NEGATIVE	cell / uL	NEGATIVE
	NEGATIVE	mmol/l	NEGATIVE
	1.015	-	1.005-1.030
	6.5	-	4.5-8.0
	NIL	HPF	NIL
	NIL	HPF	0
	NIL	HPF	0

TECHNICIAN

Dr. Akansha Jain
 DNB Pathology
 Reg - 42008 / 17227

Preeti
 DR. Preeti Tyagi
 MD PATHOLOGY , MCI/09-35



Name : Mst. ABHAY
 Age/Sex : 10 Y / M
 Consultant : KAPIL JINDAL
 Registration No

Reg. No : 218159
 Accession No. : 0250831050
 Bill / IPD No. : OB23392649

IPD/OPD: OPD
 Category : GENERAL



Accession No

Sample Collected: 31-08-2025 10:47AM
 Sample Type: EDTA BLOOD

HAEMATOLOGY*

Report Gen At : 31-08-2025 12:38PM

Test Name	Status	Results	Unit	Biological Reference Range
HAEMOGLOBIN		13.10	gm/dl	11.5-15.5
WBC	H	15.86	$10^3/\mu\text{l}$	5.0-13.0
NEUTROPHILS	H	77.40	%	45-70
LYMPHOCYTES	L	13.70	%	20-40
EOSINOPHIL		8.20	%	2-10
BASOPHIL	L	0.10	%	1-6
HAEMATOCRIT(HCT)		0.60	%	0-2%
Red Cell Count (TRBC)		40.10	%	35-45
MCV		4.67	million/cumm	4.0-5.2
MCH		85.90	f	77-95
MCHC		28.10	pg	25-33
PLATELET COUNT		32.60	g/dl	31-37
Remarks :		330.00	$10^3/\mu\text{l}$	170-450

BIOCHEMISTRY

Report Gen At : 31-08-2025 12:38PM

Sample Collected: 31-08-2025 10:47AM
 Sample Type: SERUM / PLASMA

Test Name	Status	Results	Unit	Biological Reference Range
CRP		3.9	mg/L	0.6-6.0
Remarks :				

TECHNICIAN

Dr. Akansha Jain
 DNB Pathology
 Reg - 42008 / 17227

Preeti

DR. Preeti Tyagi
 MD PATHOLOGY, MCI/09-3544



Medical Laboratory, Raj Jindal Hospital and Research Center Pvt. Ltd.

S.P. Mukherjee Nagar, Bharatpur-321001 (Raj.)
 Contact No. : 05644-294860, 9929711555, 9414025942 E-mail: rjhospital@gmail.com, www.jindalhospital.in



Name : Mst. ABHAY
 Age/Sex : 10 Y / M
 Consultant : KAPIL JINDAL



Registration No

Reg. No : 218159
 Accession No. : 0250831134
 Bill / IPD No. : 23-40101

IPD/OPD: IPD
 Category : GENERAL
 Location : ICU/ICU/8



Accession No

BIOCHEMISTRY**

Report Gen At : 31-08-2025 10:23PM

Sample Collected: 31-08-2025 10:14PM
 Sample Type: BLOOD

Test Name	Status	Results	Unit	Biological Reference Range
SODIUM	L	135.58	mmol/L	136-150
POTASSIUM	L	3.09	mmol/L	3.50-5.0
CHLORIDE	L	94.81	mmol/L	98-106
Remarks :				

SEROLOGY

Report Gen At : 08/31/25 10:23:51 PM

Sample Collected: 08/31/25 10:14:00 PM
 Sample Type: SERUM

Test Name	Status	Results	Unit	Biological Reference Range
HIV I		NON-REACTIVE		
HIV II		NON-REACTIVE		
Remarks :				

TECHNICIAN

Dr. Akansha Jain
 DNB Pathology
 Reg - 42008 / 17227

Preeti

DR. Preeti Tyagi
 MD PATHOLOGY, MCI/09-

Billing Instructions

1. Actual, 2. Package: Rs. (Excluding-Medicine, Bed, Blood, ICU, investigation) For.....Days)

3. Medicines: Own/Hospital

Provisional Diagnosis:

High Tsp/mtal fever - Attended behaviour
- ? cause - TPO other causes.

Investigations Advised:

EBC, USG W/A, CXR, LRA, ESR (Blood 45)
Urine Routine, select, m.T. test

Care Plan:

Ab CT scan Head -

Dr In find Distal & Poly. A @ 60-70 ml/L
① Mefenamic 500 mg or 8 hr
② D. 2.5 ml 250 mg 1 tab. ③
③ Parib 20 mg IV OD
④ Bedimaf 400 mg or ⑤ 9 8-why
+ Sofradex L/A used.

Diet / Nutrition Advice:

- is. VZT. K 5mg IV STAT.
- Inj. oflox 100mg IV BD.

Safe Parenting:

- Syp. Landay 15ml P/O BD.

Immunization:

→ soft diet →

Rehabilitation Advice:

→ CNS monitoring closely.
→ Phosphate Brema → stat

RMO Name: Dr. Alkash

Doctor Name: Dr. Kapil Jindal

Date & Time: 31/08/25

Date & Time: 31/08/25

Signature: [Signature]

Signature: [Signature]

DOC NO: JSSH/CNC/IT/001
5000/- day 2cu.

TECHNO
TAIVES CAMON
Page 02 of 02

Jindal Super Specialty Hospital

(A unit of Raj Jindal Hospital & Research Centre Pvt. Ltd.)



UHD :
NAME :
REF. BY DR. :
218150
MSL. ABHAY
KAPIL JINDAL

OPD / IPD : OPD
AGE / SEX : 10 Y/Male
DATE : 31-08-2025

ULTRASOUND STUDY OF WHOLE ABDOMEN

Significant Gaseous abdomen

LIVER: Liver is normal in size measuring approx (121mm), shape & echotexture. No focal mass lesion is seen. Intra hepatic biliary radicles are normal. Portal vein is normal in caliber.

GALL BLADDER: Gall bladder is well distended. The wall thickness appears normal. No evidence of calculus or mass lesion is seen.

PANCREAS: Pancreas is normal in size, shape & echotexture. No focal mass lesion is seen.

SPLEEN: Spleen is normal in size measuring approx (85mm), shape & echotexture. No focal mass lesion is seen.

BOTH KIDNEYS: Both kidneys are normal in size, shape & echotexture. Renal parenchyma appears normal. No evidence of hydronephrosis, calculus or cortical scarring is seen in either kidney.

Right kidney measures: 70 x 31 mm Left kidney measures: 81 x 35 mm

URINARY BLADDER: Urinary bladder is empty. (*Suboptimal for pelvis scan*)

PROSTATE: Prostate is grossly normal in size, shape and echotexture.

Dilated bowel loops

Fecal loaded large bowel loops are seen in abdominal cavity.

Free fluid seen between bowel loop S/o Inter loop ascites.

IMPRESSION:-

- Significant Gaseous abdomen.
- Dilated bowel loops.
- Fecal loaded large bowel loops in abdominal cavity.
- Inter loop ascites.

Kindly rule out intestinal pathology by other investigations.

Note : 1. This report is not valid for medico legal purpose. 2. Sonographic & Echo Cardio graphic Result accuracy is not 100% due to technical limitation. 3. This impression is my opinion not a diagnosis. 4. Interpret our opinion with your clinical observation.

DR. SHOBHA JINDAL
SONOLOGIST
RMC NO. 18440/90

If the result(s) of the test(s) are alarming or unexpected, the patient is advised to contact as per possible remedial advise.

Disclosure of the Sex of the foetus & female foeticide is prohibited under the law. It's a crime.
"मृणु लिंग परीक्षण करवाना जघन्य अपराध है तथा इसकी शिकायत 104/108 टोल फ्री सेवा पर की जा सकती है।"

Herjee Nagar, Bharatpur-321001 (Raj.)

644 - 294560 Helpline : 9929711555, 9414025942

Mail: rjhospital@gmail.com

web: www.jindalhospital.in



Name	MST.ABHAY	Age	010Y - M
Date	31/08/2025	Patient Id	218159
Referring Doctor	DR.KAPIL JINDAL	Center	Raj Jindal Hospital

NCCT BRAIN

Technique-

NCCT was performed on MDCT scanner and serial sections obtained from the skull base to the cranial vertex.

Observation -

The study reveals brain parenchyma and white matter to be normal attenuation pattern.

Basal ganglia and thalami are normal.

Cerebellum and brainstem are normal.

Both lateral, third and fourth ventricles are dilated with periventricular ooze likely communicating hydrocephalus. Septum is in midline.

The basal cisterns, fissures and sulci are normal.

No intracranial collection is seen.

both ocular globes, extra-ocular muscles and optic nerve sheath are normal.

No bony injury is seen,

Visualized paranasal sinuses are normal.

OPINION: CT findings reveal Both lateral, third and fourth ventricles dilated with periventricular ooze likely communicating hydrocephalus.

Adv: CECT, CSF study

Please correlate clinically.

Dr. SACCHIDANAND PURKAIT
MD (Radiodiagnosis)
Consultant Radiologist



Scan QR to download report

Dr. Manoj Kumar Singh
Dr. Dhanraj



Name : Mst. ABHAY
Age/Sex : 10 Y / M
Consultant : KAPIL JINDAL
Registration No

Reg. No : 218159
Accession No. : 0250831050
Bill / IPD No. : OB23392649

IPD/OPD: OPD
Category : GENERAL

Accession No

HAEMATOLOGY REPORT

Report Gen At : 31-08-2025 4:42PM

Sample Collected: 31-08-2025 10:47AM
Sample Type: EDTA BLOOD
Test Name
ESR
Remarks :

Status	Results
H	25

Unit
mm/1hr

Biological Reference Range
0.0-20.0

TECHNICIAN

Dr. Akansha Jain
DNB Pathology
Reg - 42008 / 17227

DR. P
MD PATHOLOGIST

Reg. No. :
Name:

R



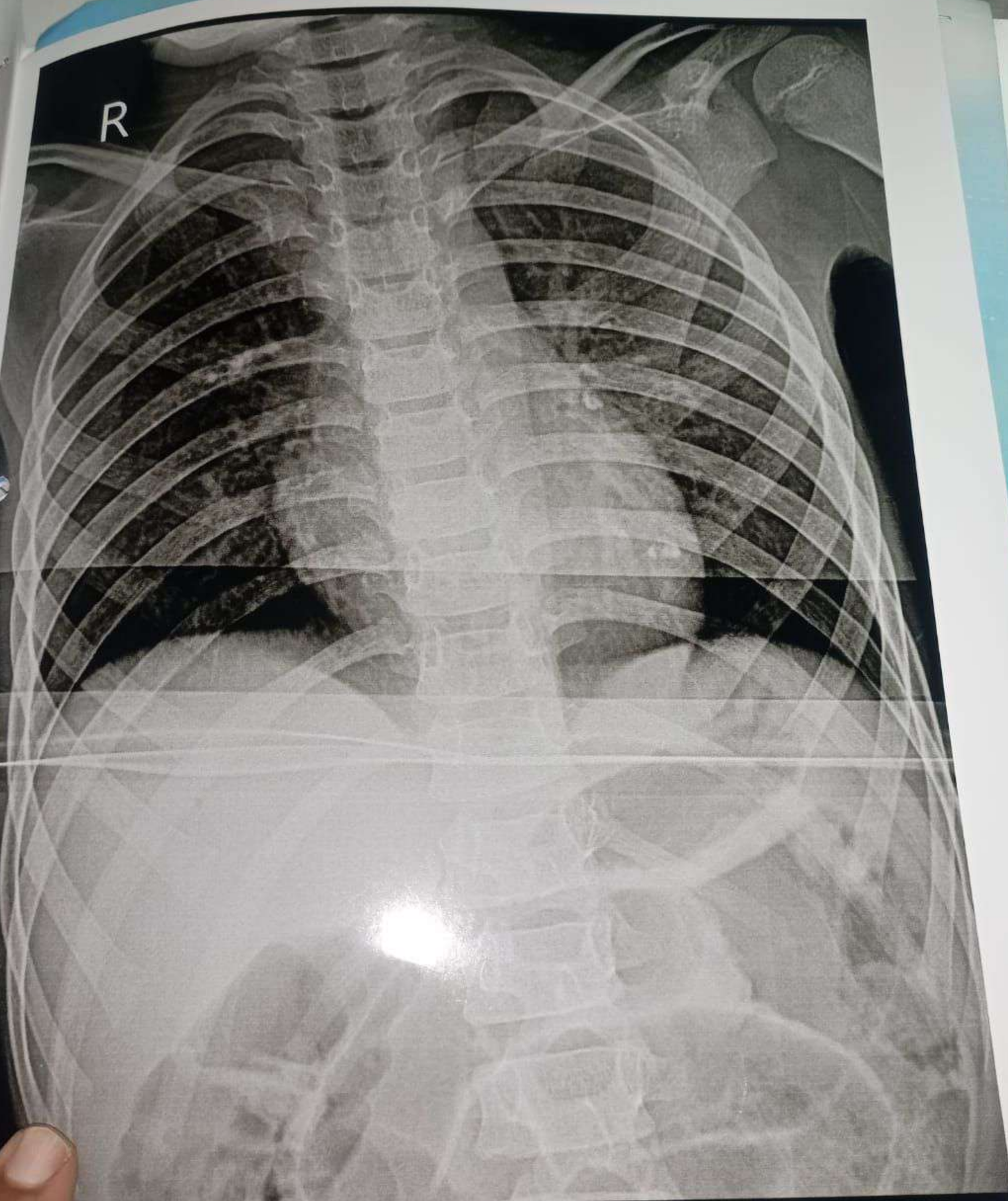

JINDAL HOSPITAL BHARATPUR
MST ABHAY 10Y M 8/31/2025 218159